# A Case of Dengue Co-infection with Microfilaria

K SARIKA<sup>1</sup>, K ANBUKKARASI<sup>2</sup>, M SAI SUDHA<sup>3</sup>, MARY LILLY<sup>4</sup>

# (CC) BY-NC-ND

Pathology Section

## ABSTRACT

Case Report

Filariasis is one of the leading causes of long term and permanent disability worldwide. One of the main problem of the disease is that it remains dormant for years but the person is still capable of transmitting the infection to others. Over the past few years dengue has emerged as a rapidly growing and widespread public health problem, with more than half of the world's population and countries at risk. Majority of cases are subclinical i.e., they are asymptomatic or present with mild flu-like symptoms which are often misdiagnosed as acute febrile illness leading to delay of treatment. Here, authors report a case of 20-year-old male, presented with continuous high grade fever for three days associated with severe headache and generalised body pain. On examination, patient was febrile and all vitals were normal. Laboratory results showed thrombocytopenia, increased haematocrit and peripheral smear findings showed leukopenia, thrombocytopenia and eosinophilia with microfilaria. Hence, this is a case of incidental finding of concurrent infection of dengue with microfilaria.

## **CASE REPORT**

A 20-year-old male, resident of North eastern India presented with continuous high grade fever for three days associated with severe headache and generalised body pain. On examination, the patient was febrile with 100.4° F and all vitals were normal.

Laboratory results showed thrombocytopenia, increased haematocrit values with dengue Non Structural protein 1 (NS1) antigen positive indicating acute infection. Peripheral smear findings showed leukopenia, thrombocytopenia and eosinophilia with microfilaria [Table/Fig-1a] in the peripheral blood. Wet mount test was done which showed motility of microfilaria [Table/Fig-1b]. The patient was treated with diethylcarbamazine for 12 days with the drug given for six days in a week along with saline infusions, tablet caripill and antibiotics with monitoring of the haematocrit values. The patient started recovering after 1 week of starting the treatment.

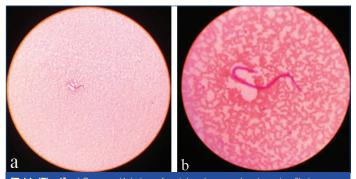

[Table/Fig-1]: a) Scanner (4x) view of peripheral smear showing microfilaria-Wuchereria Bancrofti; b) Low power (10x) view of peripheral smear showing microfilaria - Wuchereria Bancrofti with sheathed and pointed tail tip free of nuclei.

# DISCUSSION

Dengue is a mosquito borne viral infection caused by the female species of aedes aegypti. The global incidence of dengue has also been dramatically increased in the recent decades, estimated 100-400 million infections per year [1]. In India, 95% contributes to 40% of the global burden with almost 600 million people staying in filarial endemic area in nearly 20 endemic states. About 40 million people in endemic regions suffer from chronic disfiguring lymphatic filariasis, including 27 million men with testicular hydrocele, lymph scrotum or elephantiasis of the scrotum [2]. Filariasis is also a mosquito

#### Keywords: Thrombocytopenia, Vector borne, Wuchereria bancrofti

transmitted worm infection. Aedes can be a vector for both dengue and filaria in the endemic zones. Concurrent feed of the mosquito in a patient infected with both the diseases has enhanced transmission of virus capacity when compared to when the virus is ingested alone. This is due to the process called as the microfilarial enhancement of arboviral transmission because the external incubation period is decreased in these cases [3]. The immunological feature of lymphatic filariasis is an antigen determined T-helper cells type 2 (Th2) and Interleukin-10 (IL-10) with decreased T-helper cells type 1 (Th1) response. The decreased T-cell is responsible for sustained infection. So, the severity of dengue is more in case of filarial coinfection [4].

In this case, the patient presented with high degree of fever which was continuous, high grade, associated with severe headache and generalised body pain which is common to both the diseases. Dengue NS1 antigen was done which was positive indicating the recent infection of dengue. Peripheral smear findings showed leukopenia and thrombocytopenia and eosinophilia along with the incidental finding of microfilaria- *Wuchereria Bancrofti* having a translucent body, sheathed, blunt head and pointed tail tip which is free of nuclei. An increase in eosinophil count also points towards a parasitic infestation. The patient was treated with diethylcarbamazine for 12 days along with saline infusions, tablet caripill and antibiotics. The patient recovered in the course of treatment.

Concurrent infection of dengue with other infectious disease has to be kept in mind while treating a severe case of dengue since coinfection might need more specific management and may delay the recovery of the disease. A co-infection can occur with microfilaria, malaria, chikungunya, typhoid. A concurrent ingestion of microfilariae and arboviruses by mosquitoes can enhance the transmission of virus compared with when virus is ingested alone by decreasing external incubation process called as microfilarial enhancement of arboviral transmission [5].

#### CONCLUSION(S)

Acute febrile illness is the tip of an iceberg and proper investigation has to be done while dealing with a case of an acute febrile illness, especially in endemic areas. The patient presenting at the clinical set-up with fever should not only be evaluated for infectious diseases but also for parasitic infestation. Filarial co-infection can

#### www.jcdr.net

be a risk factor for severity in dengue. Co-infection should also be kept in mind since it could alter the course of treatment and leading to unnecessary consumption of antibiotics which are ineffective for parasitic infection.

#### REFERENCES

[1] Castañeda-Orjuela C, Díaz H, Alvis-Guzman N, Olarte A, Rodriguez H, Camargo G, De la Hoz-Restrepo F. Burden of disease and economic impact of dengue and severe dengue in Colombia, 2011. Value in Health Regional Issues. 2012;1(2):123-28.

#### PARTICULARS OF CONTRIBUTORS:

- 1. Postgraduate, Department of Pathology, Sree Balaji Medical College, Chennai, Tamil Nadu, India.
- 2. Assistant Professor, Department of Pathology, Sree Balaji Medical College and Hospital, Chennai, Tamil Nadu, India.
- 3. Assistant Professor, Department of Pathology, Sree Balaji Medical College and Hospital, Chennai, Tamil Nadu, India.
- 4. Professor and Head, Department of Pathology, Sree Balaji Medical College and Hospital, Chennai, Tamil Nadu, India.

# NAME, ADDRESS, E-MAIL ID OF THE CORRESPONDING AUTHOR: K Sarika.

F Block, PG Ladies Hostel, CLC Works Road, SBMCH, Chennai, Tamil Nadu, India. E-mail: sarikavaradhan93@gmail.com

#### AUTHOR DECLARATION:

- Financial or Other Competing Interests: None
- Was informed consent obtained from the subjects involved in the study? Yes
- For any images presented appropriate consent has been obtained from the subjects. Yes

- [2] Janovy R, Gerald D, Schmidt E, Larry S. Roberts' 163 foundations of parasitology. Gerald D. Schmidt e Larry S. Roberts' 164 foundations of parasitology 2000 (pp. xviii-670).
- [3] Vaughan JA, Focks DA, Turell MJ. Simulation models examining the effect of Brugian filariasis on dengue epidemics. The American Journal of Tropical Medicine and Hygiene. 2009;80(1):44-50.
- [4] Kumar A, Manchanda S, Panda PK, Jain M, Kumar V, Biswas A. Dengue coinfection microfilaria presenting with intestinal obstruction: A case report. Journal of Bangladesh College of Physicians and Surgeons. 2019;37(1):35-38.
- [5] Everything you need to know about Dengue fever. Medically reviewed 175 by Jill Seladi-Schulman, Ph.D. on November 2, 2018- Written by Mike 176 Paddock.

PLAGIARISM CHECKING METHODS: [Jain H et al.]

• iThenticate Software: Dec 08, 2021 (5%)

• Plagiarism X-checker: Jul 07, 2021

Manual Googling: Nov 19, 2021

Date of Submission: Jul 06, 2021

ETYMOLOGY: Author Origin

Date of Submission: Jul 06, 2021 Date of Peer Review: Sep 29, 2021 Date of Acceptance: Dec 01, 2021 Date of Publishing: Jan 01, 2022

Journal of Clinical and Diagnostic Research. 2022 Jan, Vol-16(1): ED04-ED05